# Canine Clinical Cases Arthrex ACP®

#### Dr. med. vet. Pierre GUEVAR, Belgium

In close collaboration with Dr. med. vet. Vincent LOUVRIER, Belgium and Prof. Dr. med. vet. Frédéric SNAPS, Belgium



#### Arthrex ACP<sup>®</sup>

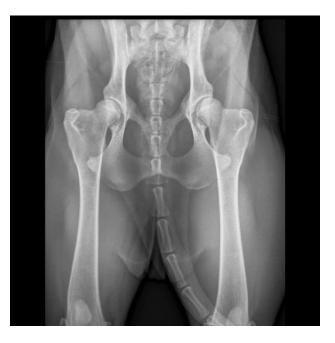

- ED = Elbow Dysplasia
- FCP = Fragmented Coronoid Process
- TPLO = Tibial Plateau Leveling Osteotomy



## **Clinical Assessment: 80% ok**

- Name of patient: Eden
- Age of patient: 2 years
- Breed: Golden Retriever
- Date of injection: 02 Jul 2013
- Pathology: ED, FCP
- Surgery: no surgery
- Anesthesia: N<sub>2</sub>O, O<sub>2</sub>, ISO
- Joint involved: left elbow
- Volume injected: 2 ml
- No. of injections: 1
- Interval: 0
- Date of checking: 11 Okt 2013
- Assessment: good
- Score 1 to 10: 8

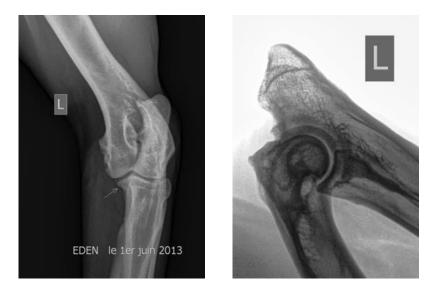

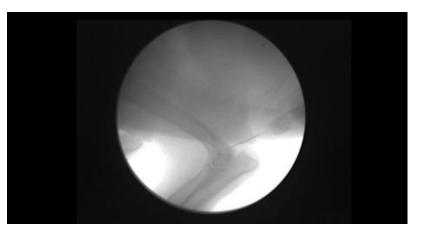



#### **Clinical Assessment: 95% ok**

- Name of patient: Albi
- Age of patient: 4 years
- **Breed**: Bernese Mountain Dog
- Date of injection: 07 Sep 2013
- Pathology: cruciate ligament, L and R
- Surgery: TPLO left
- Anesthesia: N<sub>2</sub>O, O<sub>2</sub>, ISO
- Joint involved: left and right stifle joint
- Volume injected: 3 ml each
- No. of injections: 1 each
- Interval: 0
- Date of checking: 28 Dec 2013
- Assessment: very good
- Score 1 to 10: 9

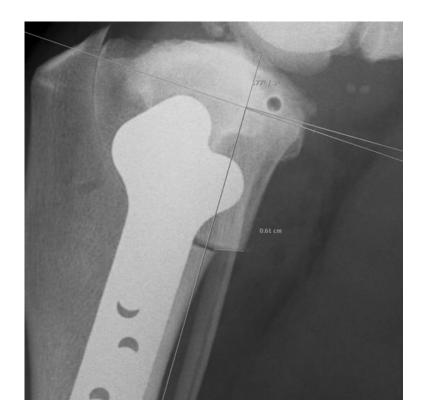



## **Clinical Assessment: 95% ok**

- Name of patient: Praline
- Age of patient: 4 years
- Breed: Labrador Retriever
- Date of injection: 18 Oct 2013
- Pathology: biceps pain, dislocation joint
- Surgery: no surgery
- Anesthesia: N<sub>2</sub>O, O<sub>2</sub>, ISO
- Joint involved: left shoulder
- Volume injected: 3 ml
- No. of injections: 1
- Interval: 0
- Date of checking: 28 Dec 2013
- Assessment: very good
- Score 1 to 10: 9

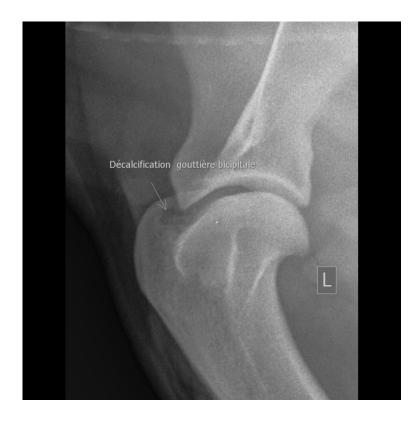



## **Clinical Assessment: 75% ok**

- Name of patient: Anibale
- Age of patient: 7 years
- Breed: American Staffordshire Terrier
- Date of injection: 07 Oct 2013
- **Pathology**: carpal medial collateral ligament
- Surgery: no surgery
- Anesthesia: N<sub>2</sub>O, O<sub>2</sub>, ISO
- Joint involved: left carpal joint
- Volume injected: 1 ml
- No. of injections: 2
- Interval: 6 months
- Date of checking: 06 Feb 2014
- Assessment: good
- Score 1 to 10: 7

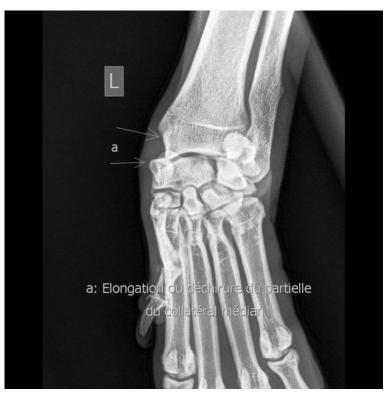



#### **Clinical Assessment: 90% ok**

- Name of patient: Henya
- Age of patient: 6 years
- Breed: Black Golden Retriever
- Date of injection: 15 Jul 2013
- Pathology: lateral carpal fracture
- Surgery: no surgery
- Anesthesia: N<sub>2</sub>O, O<sub>2</sub>, ISO
- Joint involved: left carpal joint
- Volume injected: 1 ml
- No. of injections: 2
- Interval: 2 months
- Date of checking: 23 Dec 2013
- Assessment: very good
- Score 1 to 10: 9

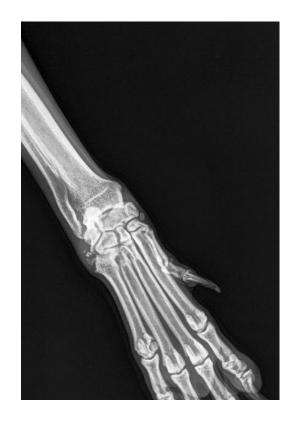



## **Clinical Assessment: 95% ok**

- Name of patient: Max
- Age of patient: 9 years
- Breed: German Shepherd Dog
- Date of injection: 07 Jul 2013
- Pathology: chondral defect
- Surgery: arthroscopy
- Anesthesia: N<sub>2</sub>O, O<sub>2</sub>, ISO
- Joint involved: right elbow joint
- Volume injected: 4 ml
- No. of injections: 1
- Interval: 0
- Date of checking: 09 Oct 2013
- Assessment: very good
- Score 1 to 10: 9

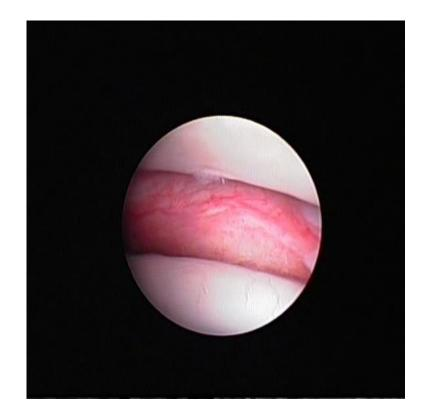



## **Clinical Assessment: 80% ok**

- Name of patient: Mary
- Age of patient: 10 years
- Breed: Labrador Retriever
- Date of injection: 23 Nov 2013
- Pathology: patella arthrosis
- Surgery: arthroscopy
- Anesthesia: N<sub>2</sub>O, O<sub>2</sub>, ISO
- Joint involved: right stifle joint
- Volume injected: 3 ml
- No. of injections: 2
- Interval: 3 months
- Date of checking: 02 Mar 2014
- Assessment: good
- Score 1 to 10: 8

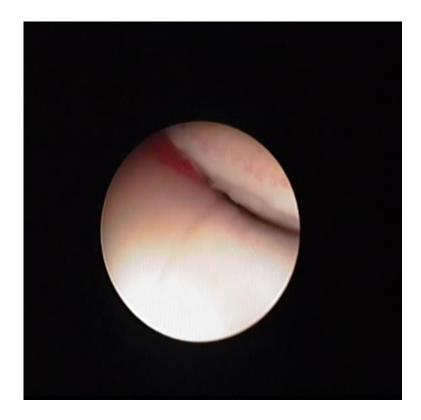



## **Clinical Assessment: 75% ok**

- Name of Patient: Marquis
- Age of Patient: 10 years
- Breed: Great Dane
- Date of Injection: 10 Oct 2013
- **Pathology**: cruciate ligament, knee arthrosis
- Surgery: left stifle
- Anesthesia: N<sub>2</sub>O, O<sub>2</sub>, ISO
- Joint involved: left stifle joint
- Volume injected: 3 ml
- No. of injections: 2
- Interval: 3 months
- Date of checking: 10 Mar 2014
- Assessment: good
- Score 1 to 10: 7

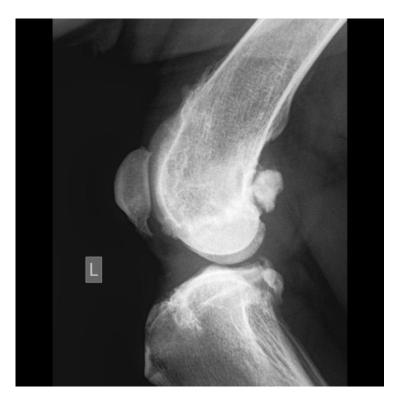



## **Clinical Assessment: 90% ok**

- Name of patient: Indy
- Age of patient: 3 years
- Breed: Cane Corso
- Date of injection: 10 Feb 2014
- **Pathology**: tibial crest fracture
- Surgery: TPLO
- Anesthesia: N<sub>2</sub>O, O<sub>2</sub>, ISO
- Joint involved: stifle joint
- Volume injected: 4 ml
- No. of injections: 2
- Interval: 2 months
- Date of checking: 13 Jul 2014
- Assessment: very good
- Score 1 to 10: 9

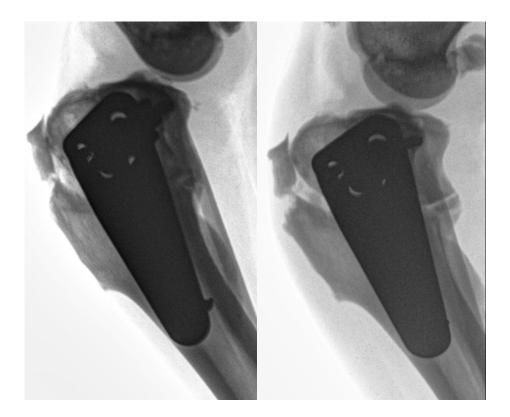



## **Clinical Assessment: 60% ok**

- Name of patient: Roméo
- Age of patient: 9 years
- Breed: Flat-Coated Retriever
- Date of injection: 12 Oct 2013
- **Pathology**: arthrosis
- Surgery: no
- Anesthesia: N<sub>2</sub>O, O<sub>2</sub>, ISO
- Joint involved: stifle joint
- Volume injected: 4 ml
- No. of injections: 3
- Interval: 3 months
- Date of checking: 12 Apr 2014
- Assessment: good
- Score 1 to 10: 6

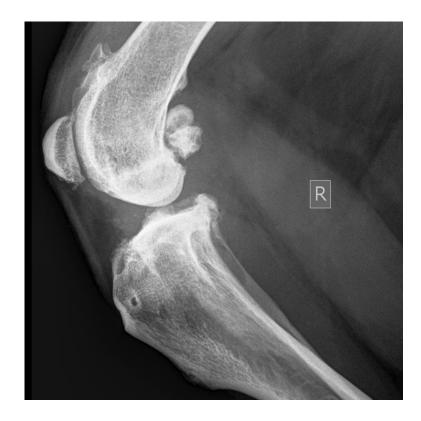



#### **Clinical Assessment: 40% ok**

- Name of patient: Karl
- Age of patient: 9 years
- Breed: Tibetan Mastiff
- Date of injection: 14 Jan 2013
- Pathology: elbow dysplasia
- Surgery: no
- Anesthesia: N<sub>2</sub>O, O<sub>2</sub>, ISO
- Joint involved: left elbow
- Volume injected: 4 ml
- No. of injections: 2
- Interval: 3 months
- Date of checking: 10 Jun 2014
- Assessment: medium
- Score 1 to 10: 4

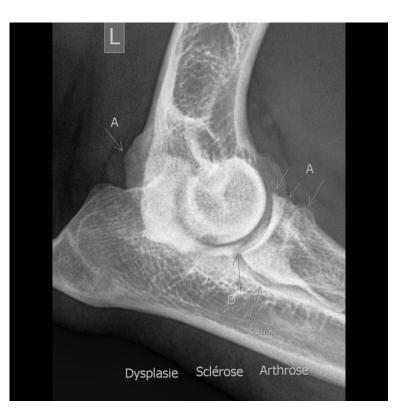



#### **Clinical Assessment: 60% ok**

- Name of patient: Stern
- Age of patient: 3 years
- Breed: English Springer Spaniel
- Date of injection: 10 Jun 2014
- Pathology: cruciate ligament, patellar luxation
- Surgery: pre op
- Anesthesia: N<sub>2</sub>O, O<sub>2</sub>, ISO
- Joint involved: right stifle joint
- Volume injected: 2 ml
- No. of injections: 1
- Interval: 0
- Date of checking: surgery scheduled
- Assessment: good
- Score 1 to 10: 8

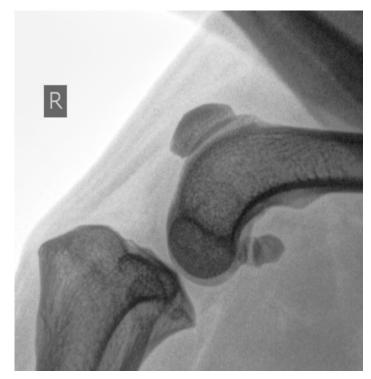



## **Clinical Assessment: 100% ok**

- Name of patient: Kim
- Age of patient: 2 years
- **Breed**: German Shepherd Dog
- Date of injection: 03 Mar 2014
- Pathology: lameness and pain
- Surgery: arthroscopy
- Anesthesia: N<sub>2</sub>O, O<sub>2</sub>, ISO
- Joint involved: right shoulder
- Volume injected: 3 ml
- No. of injections: 1
- Interval: 0
- Date of checking: 10 Jun 2014
- Assessment: no pain, no lameness
- Score 1 to 10: 10

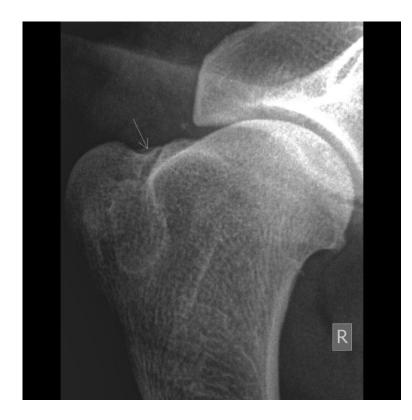



## **Clinical Assessment: 60% ok**

- Name of patient: Leon
- Age of patient: 1 year
- Breed: Bullmastiff
- Date of injection: 08 Mar 2014
- Pathology: tibial plateau deformity
- Surgery: no
- Anesthesia: N<sub>2</sub>O, O<sub>2</sub>, ISO
- Joint involved: right stifle joint
- Volume injected: 4 ml
- No. of injections: 1
- Interval: 0
- Date of checking: 05 Jul 2014
- Assessment: medium
- Score 1 to 10: 5

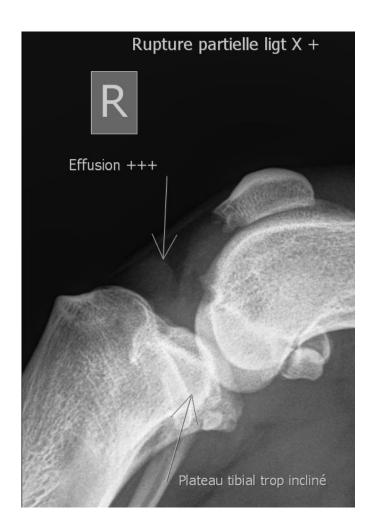



#### **Clinical Assessment: 0% ok**

- Name of patient: Morane
- Age of patient: 7 years
- Breed: French Mastiff
- Date of injection: 15 Apr 2014
- Pathology: osteosarcoma
- Surgery: no
- Anesthesia: N<sub>2</sub>O, O<sub>2</sub>, ISO
- Joint involved: distal femoral extremity
- Volume injected: 4 ml
- No. of injections: 1
- Interval: 0
- Date of checking: 07 Jul 2014
- Assessment: bad
- Score 1 to 10: 0

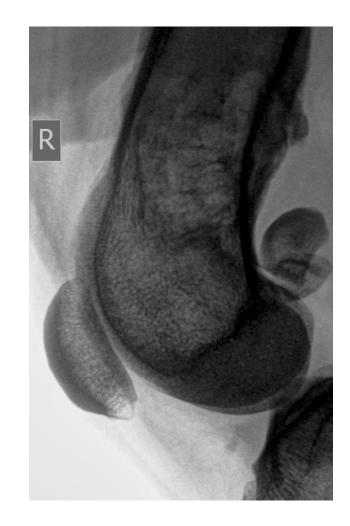



## **Clinical Assessment: 100% ok**

- Name of patient: Fanny
- Age of patient: 8 months
- Breed: Newfoundland
- Date of injection: 01 Dec 2013
- Pathology: ununited anconeal process
- Surgery: AP removal
- Anesthesia: N<sub>2</sub>O, O<sub>2</sub>, ISO
- Joint involved: left elbow
- Volume injected: 3 ml
- No. of injections: 2
- Interval: 1<sup>st</sup> 1 month pre op, 2<sup>nd</sup> 2 months later
- Date of checking: 15 Jun 2014
- Assessment: very good
- Score 1 to 10: 10

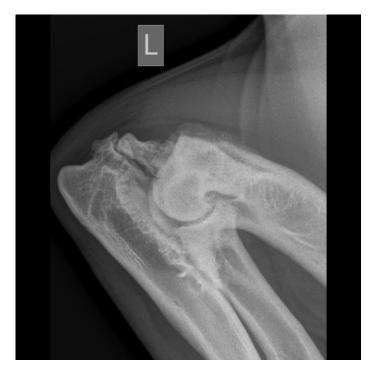



## **Clinical Assessment: 90% ok**

- Name of patient: Kino
- Age of patient: 1 year
- Breed: Belgian Shepherd Tervuren
- Date of injection: 14 Mar 2014
- Pathology: FCP
- Surgery: no surgery
- Anesthesia: N<sub>2</sub>O, O<sub>2</sub>, ISO
- Joint involved: left elbow
- Volume injected: 3 ml
- No. of injections: 2
- Interval: 2 months
- Date of checking: 04 Jun 2014
- Assessment: good
- Score 1 to 10: 8

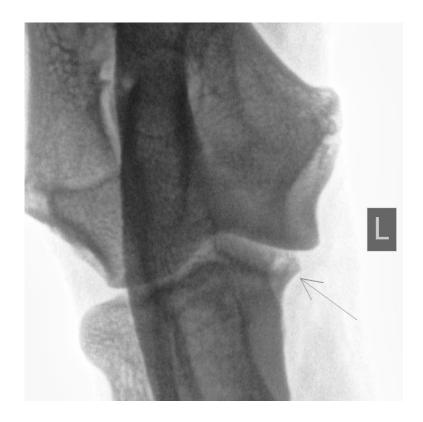



## **Clinical Assessment: 90% ok**

- Name of patient: Burna
- Age of patient: 2 years
- Breed: Golden Retriever
- Date of injection: 04 Apr 2014
- Pathology: lateral carpal joint
- Surgery: no surgery
- Anesthesia: N<sub>2</sub>O, O<sub>2</sub>, ISO
- Joint involved: carpal joint
- Volume injected: 2 ml
- No. of injections: 1
- Interval: 0
- Date of checking: 12 Jun 2014
- Assessment: good
- Score 1 to 10: 9

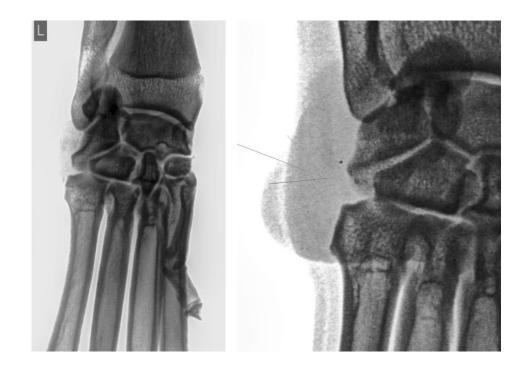



#### **Clinical Assessment: 95% ok**

- Name of patient: Sally
- Age of patient: 3 years
- Breed: Bernese Mountain Dog
- Date of injection: 04 Jan 2014
- **Pathology**: old malleolar fracture
- Surgery: no surgery
- Anesthesia: N<sub>2</sub>O, O<sub>2</sub>, ISO
- Joint involved: tibiotarsal joint
- Volume injected: 2 ml
- No. of injections: 2
- Interval: 2 months
- Date of checking: 04 Apr 2014
- Assessment: good
- Score 1 to 10: 8

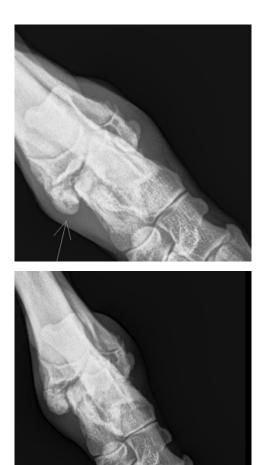



## **Clinical Assessment: 60% ok**

- Name of patient: Kino
- Age of patient: 6 months
- Breed: German Shepherd Dog
- Date of injection: 04 May 2014
- Pathology: valgus deformity of the stifle
- Surgery: scheduled
- Anesthesia: N<sub>2</sub>O, O<sub>2</sub>, ISO
- Joint involved: left and right stifle joint
- Volume injected: 6 ml
- No. of injections: 1
- Interval: 0
- Date of checking: 07 Jul 2014
- Assessment: good
- Score 1 to 10: 5



